### **Cumhuriyet Dental Journal**



Volume 19 Issue 1 doi: 10.7126/cdj.58140.5000071859



available at http://dergipark.ulakbim.gov.tr/cumudj/

**REVIEW ARTICLE** 

# Bone quality and quantity measurement techniques in dentistry

Defne Yalçın Yeler, DDS, PhD,<sup>a</sup> Melike Koraltan, DDS,<sup>a</sup> Turgay P Hocaoglu, DDS, PhD,<sup>b</sup> Canan Arslan, DDS,<sup>a</sup> Taner Erselcan, MD, PhD,<sup>c</sup> Hasan Yeler, DDS, PhD,<sup>b</sup>

<sup>a</sup> Department of Dentomaxillofacial Radiology, Faculty of Dentistry, Cumhuriyet University, Sivas, Turkey <sup>b</sup> Department of Dentomaxillofacial Surgery, Faculty of Dentistry, Cumhuriyet University, Sivas, Turkey <sup>c</sup> Department of Nuclear Medicine, Faculty of Medicine, Cumhuriyet University, Sivas, Turkey

#### ARTICLE INFO

*Article history:* Received 27-October-2015 Accepted 16-May-2015

Keywords: Mandible, Bone mineral density, Bone strenght, QCT, QUS, CBCT, Micro-CT

#### ABSTRACT

In dentistry, finding a reliable method for measurement mineral density of bone and bone strength in jaw bones is not only beneficial for implant planning, but also benefical in early diagnosis of diseases which effects the mineral density of bone like osteoporosis. Dual-energy X-ray absorptiometry (DXA) method is considered as a gold standard for measurement of bone mineral density in medicine. DXA yields quantitative information on bone structure. In addition DXA, imaging methods which given detailed qualitative information have been developed. Finding a method, which can be also applied on jaw bones and will not damage to the patient and offering a correct information that might be contrubute in dentistry especially with respect to implant and periodontal operations.

The aim of the present article, is to provide basic information to reader from past to present about main procedures on assessment of bone structure also including jaw bones and the advantages and disadvantages of these methods.

*Corresponding author at:* Defne Yalçın Yeler, Department of Dentomaxillofacial Radiology, Faculty of Dentistry, Cumhuriyet University, 58140 Sivas, Turkey. Fax: 0 346 2191237, Phone/Extension Number: 0 346 2191010-2797. E-mail: dyeler@gmail.com

#### **INTRODUCTION**

The clinical use of noninvasive methods to determine bone quality and quantity is a crucial issue.<sup>1</sup> Bone mass, structural properties (macro-microarchitecture, size), and material properties (modulus elasticitiy, mineral density of or densitometric) constitute mechanical bone.<sup>2</sup> competence of Mechanical behavior of bone is a critical factor in the attainment and maintenance of osseointegration<sup>3,4</sup> and bone strenght.<sup>5</sup> The preferred method to measure bone mineral density (BMD) is Dual Energy X-ray Absorptiometry (DXA). It is a method that directly measures the density of bone and is considered as a "gold standard" of measurement. However, DXA does not vield any information on structural characteristics of the bone<sup>6</sup> and it has been indicated that bone quantity can not explain bone fragility alone.<sup>7,8</sup> With the developments in technology, quantitative computerized tomography (QCT), quantitative ultrasound (QUS) and micro-computed tomography demonstrating the structural characteristics of the bone have started to be used.<sup>9-13</sup> In dentistry, investigations on methods ranging from morphometric methods to advanced imaging methods are still in progress for finding a method practical enough to be used in daily clinical practice. Such a method will affect the success of treatment by providing a healthy evaluation of bone quality before both periodontal and implant applications. In addition, a more practical and economic method will enable the detection of diseases such as osteoporosis from mandibula before fractures occur. The methods in the literature which are quality and quantitatively determine the bone changes are summerized in this article.

#### TECHNIQUES OF DETERMINING BONE QUALITY AND QUANTITY IN JAW BONES

#### **Radiomorphometric indexes**

Due to their ease of application, radiomorphometric indexes have been the most commonly investigated method. They are not used for the measurement of density directly. Radiomorphometric indexes depend on the measurement of the thickness and evaluation of the mandibular cortical bones in certain parts of jaw bones. The method has been used predominantly in osteoporosis research to determine the diagnostic validity of possible morphological changes in jaw bone that may be related to osteoporosis symptoms. DXA measurements have been the most common reference technique in this context. Radiomorphometric indexes studied include the following: mandibular (MCI; qualitatively cortical index considering the endosteal margin of the mandibular cortex) as follows: C1: normal (even and sharp) endosteal margin; C2 osteopenia (with semilunar defects); and C3 osteoporosis (presence of porosity and reduced cortical thickness).<sup>14-19</sup> Antegonial index (AI; mandibular cortical thickness over the C), Gonial index (GI; mandibular cortical thickness over the E), Mental index (MI; mandibular cortical thickness over the F), Panoramic mandibular index (PMI; the ratio of the thickness of the inferior mandibular cortex over the line C, the distance between the lower border of the mandible and the foramen mentale over the same line).<sup>19-22</sup> The measurement of these indexes relies on the guidelines drew on panoramic radiograms (Figure 1).

#### Fractal dimension analysis (FD)

This is a method of analysis based upon the idea that bone strength does not only

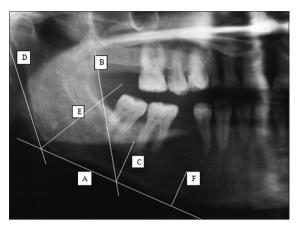

**Figure 1.** A, tangent lined to the bottom of the mandible; B, tangent lined to the anterior border of the branch; C, perpendicular to A, at the intersection of B with the bottom of the mandible; D, tangent lined to the posterior border of the branch; E, bisectrix of the angle between A and D; F, perpendicular to A, at the middle of the mental foremen (unpublished figure by Dr.Yalçın Yeler D)

depend on bone mass but also on bone structure and morphology. It is therefore necessary to evaluate bone quality as well as bone mass. It is a mathematical method used to identify complex shapes and structural models that provides numerical results.<sup>23</sup> X-rays are affected by trabecular dispersion and fractural developments as they move along a certain tissue. When bone mass is lost, bone trabecules get thinner and their integrity is impaired, which increases the number of bone marrow cavities. FD can also measure of cavity dimensions.<sup>21</sup> Measurements are obtained by translating the digital or digitalized periapical or panoramic images into binary and outline images and converting them into numerical results through a special computer software<sup>23</sup> (Figure 2).

#### Densitometric analysis (DA)

This is the measurement of bone density in radiographic films in terms of optical density. In this technique, optic density

of the bone investigated is compared with step-wedge utilized as reference. Optical density is a degree of transparency in selected areas in radiography and is expressed as radiodensity. When the DA value is zero, this means that the entire light has passed.<sup>21</sup> In this method, a metal "stepwedge" of some thickness is placed on film or cassette and is become with the selected object. In this way, the density of the object is defined in terms of the thickness of the metal. Different degrees of thickness absorb x-rays in different amounts, and different density values appear on films after bathing, depending on the thickness. These different values are measured by the densitometry device.<sup>24,25</sup>

#### DXA

It is the most practical method in daily clinical practice to measure the bone mineral density (BMD) of bones such as vertebra, femur and forearm due to its speed and accuracy.<sup>24,26-28</sup> It is defined today as the "gold standard".<sup>29</sup> In DXA, x-ray tube, which gives double-energy x rays, is used as the energy source. Two x-ray beams are used, one low and the other high (between 40-140 keV), to eliminate the effect of surrounding soft tissues on measurements. While passing through soft tissues, the absorption of the two beams of low and high energy is disproportionate. This difference makes it possible to determine only the absorption value of the bone by eliminating the value of the other structures that enter the frame along with the target bone. The result values are given in gr/cm<sup>2</sup>.<sup>24</sup>

DXA with suitable software can be used in other anatomical areas.<sup>24</sup> In clinical studies, determining BMD in mandible by DXA became possible through the efforts of Cortenetal.<sup>30</sup>In the 90s, studies on mandible using DXA then gained speed.<sup>9,24,26,31,32</sup> However, utility of DXA in mandible measurement has been limited. Because

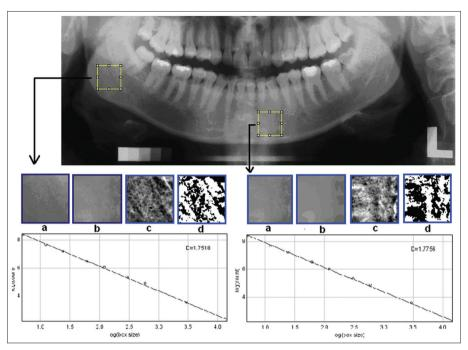

**Figure 2.** Fractal analysis of two different regions in the mandibula. Row to binary (a, d) images of the regions of interest and relating graphics show fractal dimensions (unpublished data by Dr.T.E.)

mandible contains contralateral sections. Because of the controlateral sections we can not prevent superposition. Limitations result from positioning patients requires skill and experience of the operator, patients find it hard to remain still in the same position and feel uncomfortable.<sup>16,26,27,30</sup> Orthopedic physicians commonly employ DXA to measure the bone mineral content (BMC, in gr) or BMD (in gr/cm2) of the femoral neck or spine as a method for determining patients bone strength.<sup>1,33,34</sup> However, the strength of bone is affected by both its material (or densitometric) properties and its geometric parameters and macroarchitecture). (size, shape Nevertheless, BMD acquired through the use of DXA is the local BMD, and is unable to acquire bone shape to provide structural stiffness characteristics.<sup>5,35</sup> Advantages of DXA include low cost, low radiation doses, and high accuracy.<sup>36</sup> Yet, DXA can not differentiate between, cortical and trabecular bone density.9 In addition, DXA doesn't provide the cross-sectional image and determination of the positioning is

difficult; hence, it is not appropriate for implant placement.<sup>37</sup>

#### **Quantitative CT (QCT)**

of Macroscopic assesment threedimensional (3D) bone geometry can be performed by using QCT. Unlike DXA, QCT measures volumetric density with resulting values expressed in gr/cm.<sup>9,16</sup> BMD determined by QCT or peripheral QCT (pQCT) through the appropriate conversion of the Hounsfield (or grayscale) units(HU) of the bone.<sup>6</sup> The HU values varies according to the density of the tissue. Higher values are denser. The mean HU values decreases according to the amount of mineral. Hence, the HUs can be used directly to determine bone quality alterations.<sup>38</sup> The best feature of QCT is the capability of evaluating cortical and cancellous bone mineral densities separately. Trabecular bone is approximately eight times more metabolically active than cortical bone.<sup>39</sup> QCT, which measures trabecular bone, is therefore highly sensitive to show changes in skeletal density.<sup>38</sup> An important drawback of QCT is the delivery of ionizing radiation to patients.<sup>40</sup> It is also expensive and is not widely available.<sup>38</sup>

#### СТ

CT has a capacity of preventing the superposition of irrelevant structures, high definition, and images can show axial, coronal, sagittal or any section. Because of these reasons CT a frequently used imaging.<sup>41</sup> However, due to the radiation dose of high traditional CTs, researchers have turned toward alternatives such as CBCT for evaluating bone density prior to implant practices.<sup>42</sup> approximately Pixel size of CT is 200-300 μm, whereas the average trabecular size is approximately 100 µm. Therefore, the bone density shown by CT limited. Despite these limitations, several specific programs were developed for the measurement of bone density before the implant procedure (i.e. Vimplant;Korea, SimPlant;Belgium). These programs contain diverse functions such as the measurement of bone quantity and bone density of implant placement site, tracing of the mandibular canal etc.<sup>37</sup>

#### СВСТ

It is based on volumetric tomography using a two-dimensional extended digital array providing an area detector. This is combined with a 3D x-ray beam. Two-dimensional images are made three-dimensional using software programs. CBCT offers advantages such as the lower dose of radiation, image accuracy, rapid scan time, and reduced costs.<sup>43,44</sup> Despite the excellent spatial resolution of CBCT for hard tissues during the measurement of bone density, the compatibility with HUs of conventional CT remains a problem to be solved in all types of equipment. Regardless of the type of equipment, conventional CT methods

can be presented at constant value. But the density value measured by CBCT varies depending on the type of equipment, and the values do not concur with the density values of conventional CT methods.<sup>37</sup> CBCT data have a larger amount of scattered x-rays than conventional spiral-CT. This may enhance the noise of reconstructed images and thus affect the low contrast detectability.<sup>45</sup> Because of scatter and artefact, HU values in CBCT are not valid and therefore the method of correlating BMD to HU values from CBCT is not ideal. Moreover, the scatter and artefact in CBCT worsen around the inhomogeneous tissues with reduced HU values up to 200 HU.46 This information confirms that the HU in CBCT is not a valid method for bone quality assessment.47

#### QUS

QUS measurements of bone have been proposed as a radiation-free, non-invasive technique to screen and identify patients at risk for osteoporosis.<sup>48</sup> The advantages for the use of QUS in the assessment of bone status in children and adolescents lie in its lack of ionizing radiation, ease of use, portability, and low cost. Despite its proven advantages, the use of QUS remains controversial, due to scarce knowledge of the physical mechanism of ultrasound in assessing bone characteristics and the difficulty in comparing the results obtained by QUS with those acquired by DXA.<sup>49</sup> QUS presents the advantage to be modified not only by bone density, but also by bone architecture and quality.<sup>12</sup> The calcaneus is chosen for measurements because it is an easily accessible site rich in trabecular bone, evolving with age in parallel to lumbar vertebrae.<sup>50</sup> This site would be particularly interesting in patients with vertebral deformities, aortic or paravertebral calcifications, or even in the elderly in whom DXA of the spine is less accurate.<sup>51</sup>

#### Micro-computed tomography (micro-CT)

In the past 10 years, micro-CT has been commonly used in laboratories to examine the trabecular and cortical bone measurements.<sup>52-55</sup> Bouxsein et al.<sup>55</sup> indicated that micro-CT scans can be considered the gold standard for evaluating the trabecular bone structure.<sup>55</sup> It provide a spatial representation of bone formation at the implant surface and peri-implant region up to a few microns or even better, and can evaluate both qualitative and quantitative morphometry of bone integration around dental implant.<sup>13</sup> In another study, human cadaveric maxillary and mandibular trabecular bone with 3D morphometric data acquired through micro-CT were analyzed and correlated with bone density measurement in HU scale and Lekholm-Zarb bone classification.<sup>2,3</sup> This device offers a much better image resolution than CBCT, but the long scanning time, high radiation dosage and size limitations hinder its clinical use.6 In addition, it is quite costly.<sup>56</sup>

#### High resolution-MR (HR-MRI)

HR-MRI allows nonionizing 3D imaging of the trabecular network at peripheral sites. During scanning, a strong magnetic field and a series of radiofrequency (RF) pulses are applied to the specimen to generate 3D images of the hydrogen in water within skeletal tissues. Bone tissue generates no signal in standart MR images as a result of the low water content of the tissue and the chemical environment of the protons within the bone matrix. When the marrow is imaged, trabeculae appear as a dark space within the bright marrow.<sup>57</sup> Resolutions as small as approximately 50x50x200 micron have been achieved ex vivo<sup>58</sup> and resolution of 156x156x300 micron are typical in vivo.<sup>59</sup> Consequently MRI based trabecular morphologic parameters are also affected

by partial volume effects.<sup>60</sup> The MRI based trabecular measures are correlated with their counterparts measured by micro-CT and MRI can detect age and disease induced changes in trabecular morphology.<sup>61</sup> A critical advantage of this technique is the ability to generate 3D images of bone geometry and microarchitecture without ionizing radiation. Disadvantages of the tecnique include the long scan times required for high-resolution images of trabecular bone.<sup>40</sup>

## Studies using various densitometry methods

In most studies on radiomorphometric indexes, the study group is composed of postmenopausal osteoporotic women whose bone densities are considerably diminished. Some researchers stated that radiomorphometric indexes could be useful in determining low bone density. Mahl et al. reported that, PMI specifity is found to be low, in normal, osteopenic and osteoporotic individuals, all indexes can be useful.<sup>20</sup> Vlasiadis et al. reported that in postmenopausal patients indexes can be beneficial in the early diagnosis of osteoporosis.<sup>14</sup> Ledgerton et al. reported among the radiomorphometric that analyses, MCI had excellent reliability and repeability.<sup>17</sup> Bollen et al. and Taguchi et al. demonstrated that MCI could be used as an indicator of skeletal BMD, the risk of osteoporotic fractures or bone turnover.<sup>62-64</sup> None the less, other researchers, who encountered problems associated with the repeatability and accuracy of these evaluations, considered these problems as a barrier to the practical use of indexes.<sup>17,65</sup> There are also researchers who claim that the indexes used with this purpose cannot be able to distiguish between osteoporotic/osteopenic individuals.<sup>16</sup> In the study of Drozdzowska et al. no statistically significant correlation was found between MCI and PMI values on panoramic radiographs and DXA and QUS measurements on patients without teeth.<sup>16</sup> Çakur et al. used indexes with mandibular DXA. No relation between skeletal and mandibular bone mineral density was identified using indexes or mandibular DXA.<sup>27</sup>

Radiographic densitometry of the mandible has been performed in a number of studies, using both intra-oral<sup>66-69</sup> and panoramic radiographs.<sup>69,70</sup> Devlin and Homer showed that panoramic radiographs taken with a cassette fitted with a nickel step wedge, could be used to provide a quantitative measure of mandibular bone mineral content in vitro.<sup>71</sup> In the in vivo study of the same investigators, panoramic densitometric measurements were compared with DXA and were not found to be related to mandibular BMC.<sup>24</sup> It was stated that these disappointing results are due to superposition of anatomic structures on step wedge. In the study of Mohajery and Brooks<sup>69</sup>, it was concluded that panoramic densitometric analysis can not be used in mandibuler BMD measurements.<sup>69</sup> In another study, the value of both maxilla and mandible in osteoporosis diagnosis with densitometry was investigated. The results showed that premolar area can be useful in density evaluations.<sup>31</sup>

FD method is useful for detecting and quantifying changes in alveolar process bone mineral content<sup>72-74</sup> and is unaffected by variations in exposure, alignment, and choice of regions of interest (ROI).75,76 Khosrovi et al.<sup>77</sup> reported lower FD values in a periodontally compromised population, and Otis et al.78 have used FD values to investigate the effects of the quality and quantity of the bone on the extent of apical root resorption. Shrout et al.75 confirmed that FDs of digitized radiographs of mandibular alveolar bone in periodontitis patients were different from those in healthy controls.<sup>75</sup> However, FD analysis is less predictive than CT's in the

differentiation of type II and type III bones in Lekholm ve Zarb classification.<sup>37</sup>

FD analyses are also used to investigate the effect of systemic diseases on the density of mandible. However, some authors have reported increased FD with decalcification/osteoporosis<sup>76,79,80</sup>, whereas others determined decreasing values for the FD with decalcification.<sup>81,82</sup> In contrast, Yaşar and Akgünlü<sup>83</sup> argued the difference in FD values in osteoporotic and nonosteoporotic individuals who do not have any statistical significance.<sup>83</sup>

Mandibular measurements can be a reliable indicator for osteoporosis, suggested that mandible and other skeletal areas can be related in terms of bone density. Corten et al. suggested using DXA as a means of investigating bone density in the mandible.<sup>30</sup> Horner et al.<sup>26</sup> showed positive correlation between mandible and overall skeleton. Cakur et al. performed similar studies but found no correlation between mandible and other areas.<sup>27</sup> Bone mineral content of mandible has been studied with dual photon absorptiometry (DPA) as well. In the study of Von Wovern<sup>32</sup>, both the forearm and mandible measurements were carried out with DPA, and a significant correlation between both bones was demonstrated.<sup>32</sup> Drozdzowska et al., demonstrated that there was significant correlation between hip DXA measurements and mandibular BMD on edentulous patients (except for trochanteric BMD).<sup>16</sup> In the same study, it was stated that mandibular BMD can be a suitable measurement tool in the diagnosis of patients with osteoporosis.<sup>16</sup> Drage et al., found in their study on edentulous patients that mandibular BMD and hip BMD values were compatible.<sup>84</sup> In this study, it was stated that, hip and lumbar spine BMD's are not reliable in the prediction of maxillar bone density.<sup>84</sup> In a study examining the dentate state and lumbar spine BMD dentate women had a higher lumbar BMD. They concluded that edentulous patients may be more susceptible to osteoporosis or that a functioning dentition inhibits or delays the progress of osteoporosis (presumably because of better nutritional status of dentate subjects).<sup>85</sup> However, other workers have shown that there is no relationship between the number of teeth present and skeletal BMD.<sup>86,87</sup> In a QMRI study comparing mandibular trabecular bone quality between edentulous and dentate patients, any relationship between dental status and bone quality could not be shown.<sup>88</sup>

In addition. bone densitometric parameters (volumetric BMD), QCT and pQCT are able to acquire geometric parameters (cross-sectional area[CSA],cross-sectional moment of inertia [CSMI],and bone strength index[BSI]).<sup>10,11</sup> CSMI, which is derived from bone density and geometric models, has been reported to give a slightly better estimation of bone strength than bone mass measured by DXA.<sup>5,35,89-91</sup> OCT was stated to be more practical than DXA for implant theraphy, since it provides accurate infromation on bone quality and quantity.<sup>92,93</sup> Lindh et al. examined trabecular bone in mandible and stated that QCT can be useful in determining bone mineral density in mandible before placing the implant.9

CT is the most objective method for use in evaluating bone quality, despite basic limits caused by pixel size; the values obtained more strongly correlated with actual bone quality as HUs than those provided by any other method. Bassi et al. claimed that correct results can be obtained from CTs in trabecular bone evaluations on bone density of mandible with and without teeth.<sup>94</sup>

CBCT has been widely used to evaluate alveolarbone density prior to dental implant placement.<sup>95-97</sup> Ferrare et al. reported that the regions of thin bone tissue may not be visualized on CBCT images.<sup>98</sup> There are risks of underestimating bone measurements with CBCT and assuming bone loss that does not exist clinically. Although the difference of the bone high measurement was small, the clinical relevance must be analyzed in the interpretation of CBCT. Bilhan et al. concluded that HU values could be a misleading diagnostic tool for the determination of bone density alone.<sup>47</sup> However, Nomura et al.stated that it may be possible to evaluate the BMC from the voxel values of dental CBCT.<sup>99</sup>

Micro-CT is currently the most accurate method for measuring BMD, the shape of bones, and the structural parameters of trabecular bone; however, size limitations mean that this technique can only be applied to animal models.<sup>6</sup> The ability of micro-CT to accurately analyze the bone microstructure has been assessed by direct comparison with conventional histomorphometry, with the results showing a correlation coefficient exceeding 0,7.<sup>100</sup> This indicates that micro-CT is an ideal method for evaluating the morphology and microstructure of bones.<sup>100</sup>

In conclusion nowadays, it is stated that the quantitative evaluation is important on bone measurement and qualitative evaluation as well. However, a device that collects all of the appropriate equipment with multiple advantages for clinical use is not available, which can make both evaluation of bone quality and quantity and prevent damage to the patient. The present methods offers with these requirements separately. Especially CBCT is often used in the assessment of bone structure in dentistry with less radiation advantages. But CBCT has artefact and scatter problems which give rise to unreliable HU assessments. Therefore the method of correlating BMD to HU values from CBCT is not ideal. CT is currently considered to be the best method of radiographic evaluation.

and has the potential to be developed for use in conjunction with different software systems. Yet, HR-MRI's can also be a more promising method since it is non-invasive.

#### REFERENCES

- Kanis JA, Borgstrom F, De Laet C, Johansson H, Johnell O, Jonsson B, Oden A, Zethraeus N, Pfleger B, Khaltaev N. Assessment of fracture risk. Osteoporos Int 2005Jun;16(6):581-589.
- Fanuscu M I, Chang TL. Threedimensional morphometric analysis of human cadaver bone: microstructural data from maxilla and mandible. Clin Oral Implants Res 2004;15:213–218.
- 3. Lekholm U, Zarb GA. Patient selection and preparation. In: Branemark P I, Zarb G A, Albrektsson T (eds). Tissue Integrated Prostheses: Osseointegration Chicago: in Clinical Dentistry. Quintessence, 1985: 199-209.
- Misch C E. Density of bone: effect on treatment planning, surgical approach, and healing. In: Misch CE (ed). Contemporary Implant Dentistry. USA,St. Louis,Mo: Mosby,1993:469–485.
- Moisio K, Podolskaya G, Barnhart B, Berzins A, Sumner D. pQCT provides better prediction of canine femur breaking load than does DXA. J Musculoskelet Neuronal Interact 2003;3:240–245.
- 6. Hsu JT, Wang SP, Huang HL, Chen YJ, Wu J, Tsai MT. J The assessment of trabecular bone parameters and cortical bone strength: A comparison of micro-CT and dental cone-beam CT. Biomech 2013Oct;46(15):2611-2618.
- **7.** McCreadie BR, Goldstein SA. Biomechanics of fracture: is bone mineral density sufficient

to assess risk? J Bone Miner Res 2000;15:2305–2308.

- Genant HK, Cooper C, Poor G, et al. Interim report and recommendations of the World Health Organization Task-Force for Osteoporosis. Osteoporos Int. 1999;10:259–264.
- **9.** Lindh C, Nilsson M, Klinge B, Petersson A. Quantitative computed tomography of trabecular bone in the mandible. Dentomaxillofac Radiol 1996;25:146-150.
- Ferretti J. Perspectives of pQCT technology associated to biomechanical studies in skeletal research employing rat models. Bone 1995;17:353–364.
- 11. Ferretti J L, Capozza R F, Zanchetta J R. Mechanical validation of a tomographic (pQCT) index for noninvasive estimation of rat femur bending strength. Bone 1996;18:97–102.
- Brandenburger GH.Clinical determination of bone quality: is ultrasound an answer? Calcif Tissue Int 1993;53 (Suppl1):151-156.
- 13. Park YS, Yi KY, Lee I S, Jung YC. Correlation between microtomography and histomorphometry for assessment of implant osseointegration. Clin Oral Implants Res 2005;16(2):156–160.
- Vlasiadis 14. ZK, Skouteris AC, Velegrakis AG, Fragouli I. Neratzoulakis MJ, Damilakis J. Koumantakis EE. Mandibular radiomorphometric measurements as indicators of possible osteoporosis in postmenopausal women. Maturitas. 2007;58:226-235.
- 15. Wical KE, Swoope CC. Studies of residual ridge resorption. Part I. Use of panoramic radiographs for evaluation and classification of mandibular resorption. J Prosthet Dent 1974July;32:7-12.
- 16. Drozdzowska B, Pluskiewicz W,

Tarnawska B. Panoramic based mandibular indices in relation to mandibular bone mineral density and sketal status assessed by dual energy X ray absorptiometry and quantitative ultrasound. Dentomaxillofac Radiol 2002;31:361-367.

- Ledgerton D, Horner K, Devlin H, Worthington H. Radiomorphometric indices of the mandible in a British female population. Dentomaxillofac Radiol 1999;28:173-181.
- **18.** Ledgerton D. Horner К, Devlin Worthington H. Η, Panoramic mandibular index radiomorphometric as а tool: assessment of precision. an Dentomaxillofac Radiol 1997;26:95-100.
- **19.** Sumona Pal, Sunita Amrutesh. Evaluation of panoramic radiomorphometric indices in Indian population. Cumhuriyet Dent J 2013;16(4):273-281.
- 20. Mahl CRW, Licks R, Fontanella VRC. Comparison of morphometric indices obtained from dental panoramic radiographyforidentifyingindividuals with osteoporosis/osteopenia. Radiol Bras 2008;41:183-187.
- Law AN, Bollen AM, Kuang Chen SSU. Detecting osteoporosis using dental radiographs: a comparison of four methods. J Am Dent Assoc. 1996;127:1734-1742.
- **22.** Klemetti E, Kolmakov S, Kroger H. Pantomography in assessment of the osteoporosis risk group. Scand J Dent Res 1994;102:68-72.
- 23. Tosoni GM, Lurie AG, Cowan AE, Burleson JA, Brazil A, Farmington CT. intensity Pixel and fractal analyses: detecting osteoporosis in perimenopausal and postmenopausal women by using digital panoramic Surg images. Oral Oral Med Oral Pathol Oral Radiol Endod 2006;102:235-241.

- 24. Horner K, Devlin H. The relationship between mandibular bone mineral density and panoramic radiographic measurements. J Dent 1998;26:337-343.
- **25.** Bonnick SL, Lewis LA. Bone densitometry for technologists. Totowa (NJ): Humana Press Inc 2006.
- 26. Horner K, Devlin H, Alsop CW, Hodgkinso IM, Adams JE. Mandibular bone mineral density as a predictor of skeletal osteoporosis. Br J Radiol. 1996;69:1019-1025.
- 27. Çakur B, Dağıstan S, Şahin A, Harorlı A, Yılmaz AB. Reliability of mandibular cortical index and mandibular bone mineral density in the detection of osteoporotic women. Dentomaxillofac Radiol 2009;38:255-261.
- **28.** Drozdzowska B, Pluskiewicz W. Longitudinal changes in mandibular bone mineral density compared with hip bone mineral density and quantitative ultrasound at calcaneus and hand phalanges. Br J Radiol 2002;75:743-747.
- **29.** Sim LH, van Doorn T. Radiographic measurement of bone mineral: reviewing dual energy x-ray absorptiometry. Australas Phys Eng Sci Med 1995;18:65-80.
- **30.** Corten FGA, Van't Hof MA, Buus WCAM, Hoppenbrouwers P, Kalk W, Corstens FHM. Measurement of mandibuler bone density ex vivo and in vivo by dual-energy x-ray absorbtiometry. Arch Oral Biol 1993;38:215-219.
- **31.** Nackaerts O, Jacobs R, Devlin H, Pavitt S, Bleyen E, Yan B, Borghs H, Lindh C, Karayianni K, van der Stelt P, Marjanovic E, Adams JE, Horner K. Osteoporosis detection using intraoral densitometry. Dentomaxillofac Radiol 2008;37:282-287.
- **32.** Von Wovern N. In vivo measurement of bone mineral content of mandibles

by dual photon absorbtiometry. Scand J Dent Res 1985;93:162-168.

- **33.** Link TM.Osteoporosis imaging: state of the art and advanced imaging. Radiology 2012Apr;263(1):3-17.
- 34. Tanner SB. Dual-energy X-ray absorptiometry in clinical practice: new guidelines and concerns. Curr Opin Rheumatol 2011Jul;23(4):385-388.
- **35.** Siu WS, Qin L, Leung KS. pQCT bone strength index may serve as a better predictor than bone mineral density for long bone breaking strength. J Bone Miner Metabol 2003;21:316–322.
- 36. National Osteoporosis Society Advisorv Scientific Committee. for Priorities Prevention. Osteoporosis: A Decision-Making Document for Diagnosis and Prevention. Bath, United Kingdom: National Osteoporosis Society; 1994.
- Kyung-In Jeong, Su-Gwan Kim, Ji-Su Oh, and Mi-Ae Jeong. Consideration of Various Bone Quality Evaluation Methods. Implant Dent 2013;22(1):55-59.
- Celenk C, Celenk P. Bone Density Measurement Using Computed Tomography. In: Luca Saba(ed). Computed Tomography-Clinic Applications, 2012.
- **39.** Reinbold WD, Genant HK, Reiser UJ, Harris ST, Ettinger B. Bone mineral content in early postmenopausal and postmenopausal osteoporotic women: Comparison of measurement methods. Radiology 1986;160:469-478.
- **40.** Eve Donnelly PhD. Methods for assessing bone quality. Clin Orthop Relat Res 2011;469:2128–2138.
- **41.** White SC, Pharoah MJ. Oral radiology. Principles and interpretation (6<sup>th</sup> ed). St. Louis: Mosby; 2009.
- **42.** Barone A, Covani U, Cornelini R, Gherlone E. Radiographic bone density around immediately loaded

oral implants.A case series. Clin Oral Implants Res. 2003;14:610-615.

- **43.** Scarfe WC, Farman AG, Skovic P. Clinical application of conebeam computed tomography in dental practice. J Can Dent Assoc 2006;72:75-80.
- **44.** Hao Y, Zhao W, Wang Y, Yu J, Zou D. Assessments of jaw bone density at implant sites using 3D cone-beam computed tomography. Eur Rev Med Pharmacol Sci 2014;18:1398-1403.
- **45.** Endo M, Tsunoo T, Nakamori N, Yoshida K. Effect of scattered radiation on image noise in cone beam CT. Med Phys 2001;28:469–474.
- **46.** Yoo S,Yin FF. Dosimetric feasibility of cone-beam CT-based treatment planning compared to CT-based treatmentplanning.IntJRadiatOncol Biol Phys 2006;66(5):1553–1561.
- **47.** Bilhan H, Arat S, Geckili O. How Precise Is Dental Volumetric Tomography in the Prediction of Bone Density? Int J Dent 2012;2012:348908.
- **48.** Moris M, Peretz A, Tjeka R, Negaban N, Wouters M, Bergmann P. Quantitative ultrasound bone measurements: normal values and comparison with bone mineral density by dual X-ray absorptiometry. Calcif Tissue Int 1995 Jul;57(1):6-10.
- **49.** Caffarelli J, Hayek MD, Tomai Pitinca R, Nuti S, Gonnelli A. Comparative Study of Dual-X-ray Absorptiometry and Quantitative Ultrasonography for the Evaluating Bone Statusin Subjects with Rett Syndrome Calcif Tissue Int 2014 Sep;95(3):248-256.
- 50. Miller CG, Herd RJ, Ramalingam T, Fogelman I, Blake GM. Ultrasonic velocity measurements through the calcaneus: which velocity should be measured? Osteoporos Int 1993Jan;3(1):31-35.
- **51.** Kotzki PO, Buyck D, Leroux JL, Thomas E, Rossi M, Blotman F. Measurement of the bone mineral

density of the os calcis as an indication of vertebral fracture in women with lumbar osteoarthritis. Br J Radiol 1993Jan;66(781):55-60.

- 52. Swain M V and Xue J. State of the art of micro-CT applications in dental research. Int J Oral Sci 2009;1(4):177–188.
- 53. Bagi CM, Berryman E, Moalli MR. Comparative bone anatomy of commonly used laboratory animals: implications for drug discovery. Comp Med 2011Feb;61(1):76-85.
- 54. Bensamoun SF. Hawse JR. Subramaniam M. Ilharreborde B. Bassillais Benhamou Α. CL. Fraser DG, Oursler MJ, Amadio PC, An KN, Spelsberg T C. TGF beta inducible early gene-1 knockout mice display defects in bone strength and microarchitecture. Bone 2006;39:1244-1251.
- **55.** Bouxsein ML, Boyd SK, Christiansen BA, Guldberg RE, Jepsen KJ, Müller R. Guidelines for assessment of bone microstructure in rodents using micro-computed tomography. J Bone Miner Res 2010;25:1468–1486.
- **56.** Bettina Basrani, Endodontic Radiology, 2<sup>nd</sup> Edition.2012.
- Carballido-Gamio J, Majumdar S. Clinical utility of microarchitecture measurements of trabecular bone. Curr Osteoporos Rep 2006;4:64–70.
- 58. Chung HW, Wehrli FW, Williams JL, Kugelmass SD, Wehrli SL. Quantitative analysis of trabecular microstructure by 400 MHz nuclear magnetic resonance imaging. J Bone Miner Res 1995;10:803–811.
- **59.** Kazakia GJ, Majumdar S. New imaging technologies in the diagnosis of osteoporosis. Rev Endocr Metab Disord. 2006;7:67–74.
- **60.** Majumdar S, Kothari M, Augat P, Newitt DC, Link TM, Lin JC, Lang T, Lu Y, Genant HK. High-resolution

magnetic resonance imaging: three-dimensional trabecular bone architecture andbiomechanical properties. Bone 1998;22:445–454.

- **61.** Majumdar S, Genant HK, Grampp S, Newitt DC, Truong VH, Lin JC, Mathur A. Correlation of trabecular bone structure with age, bone mineral density, and osteoporotic status: in vivo studies of the distal radius using high resolution magnetic resonance imaging. J Bone Miner Res. 1997;12:111–118.
- **62.** Bollen AM, Taguchi A, Hujoel PP, Hollender LG. Case control study on self reported osteoporotic fractures and mandibular cortical bone. Oral Surg Oral Med Oral Pathol Oral Radiol Endod 2000;90:518-24.
- **63.** Taguchi A, Sugino N, Miki M, Kozai Y, Mochizuki N, Osanai H, et al. Detecting young Japanese adults with undetected low skeletal bone density using panoramic radiographs. Dentomaxillofac Radiol. 2011;40:154-59.
- **64.** Taguchi A, Sunada M, Krall E, Nakamoto T, Ohtsuka M, Suei Y, et al. Relationship between dental panoramic radiographic findings and biochemical markers of bone turnover. J Bone Miner Res 2003:18:1689-1694.
- **65.** Devlin H, Horner K. Mandibular radiomorphometric indices in the diagnosis of reduced skeletal bone mineral density. Osteoporos Int 2002;13:373-378.
- 66. Kribbs P J, Chesnut C H, Ott S M, Kilcoyne R F. Relationships between mandibular and skeletal bone in an osteoporotic population. J Prosthet Dent 1989;62:703–707.
- 67. Kribbs P J, Chesnut C H, Ott S M, Kilcoyne R F. Relationships between mandibular and skeletal bone in a population of normal women. J Prosthet Dent 1990;63:86–89.

- **68.** Kribbs PJ. Comparison of mandibular bone in normal and osteoporotic women. J Prosthet Dent 1990;63:218–222.
- **69.** Mohajery M, Brooks S L. Oral radiographs in the detection of early signs of Osteoporosis. Oral Surg Oral Med Oral Pathol 1992;73:112–117.
- 70. Horner K, Devlin H. Clinical bone densitometric study of mandibular atrophy using dental panoramic tomography. J Dent 1992 Feb;20(1):33-37.
- **71.** Devlin H, Horner K. Measurement of mandibular bone mineral content using the dental panoramic tomogram. Journal of Dent 1991;19:116–120.
- 72. Prouteau S, Ducher G, Nanyan P, Lemineur G, Benhamou L, Courteix D. Fractal analysis of bone texture: a screening tool for stress fracture risk? Eur J Clin Invest 2004;34:137–142.
- **73.** Southard TE, Southard KA, Krizan KE, Hillis SL, Haller JW, Keller J, et al. Mandibular bone density and fractal dimension in rabbits with induced osteoporosis. Oral Surg Oral Med Oral Pathol Oral Radiol Endod 2000;89:244–249.
- 74. Yu YY, Chen H, Lin CH, Chen CM, Oviir T, Chen SK, et al. Fractal dimension analysis of periapical reactive bone in response to root canal treatment. Oral Surg Oral Med Oral Pathol Oral Radiol Endod 2009;107:283–288.
- **75.** Shrout MK, Hildebolt CF, Potter BJ. The effect of varying the region of interest on calculations of fractal index. Dentomaxillofac Radiol 1997;26:295–298.
- 76. Webber RL, Hazelrig JB, van der Berg HR, Lemons JE. Evaluation of site-specific differences in trabecular bone using fractal geometry. J Dent Res 1991;70:528.(Abstr 2095).
- **77.** Khosrovi PM, Kahn AJ, Majumdar HK, Genant CA. Fractal analysis of dental

radiographs to assess trabecular bone structure. J Dent Res 1995;74:173. (Abstr 1294).

- **78.** Otis LL, Hong JSH, Tuncay OC. Bone structure effect on root resorption. Orthod Craniofac Res 2004;7:165–177.
- **79.** Ruttimann UE, Webber RL, Hazelrig JB. Fractal dimension from radiographs of peridental alveolar bone: a possible diagnostic indicator of osteoporosis. Oral Surg Oral Med Oral Pathol 1992;74:98–110.
- 80. White SC, Rudolph DJ. Alterations of the trabecular pattern of the jaws in patients with osteoporosis. Oral Surg Oral Med Oral Pathol Oral Radiol Endod 1999;88:628–35.
- 81. Shrout MK, Roberson B, Potter BJ, Mailhot JM, Hildebolt CF. A comparison of 2 patient populations using fractal analysis. J Periodontol 1998;69:9–13.
- **82.** Güneri P, Göğüş S, Tuğsel Z, Ozturk A, Gungor C, Boyacıoğlu H. Clinical efficacy of a new software developed for dental digital subtraction radiography. Dentomaxillofac Radiol. 2006;35:417–21.
- **83.** Yaşar F,Akgünlü F. The differences in panoramic mandibular indices and fractal dimension between with and without spinal osteoporosis. Dentomaxillofac Radiol 2006;35:1-9.
- 84. Drage NA, Palmer RM, Blake G, Wilson R, Crane F, Fogelman I. A comparison of bone mineral density in the spine, hip and jaws of edentulous subjects.Clin Oral Implants Res. 2007Aug;18(4):496-500.
- **85.** Bando K, Nitta H, Matsubara M, Ishikawa I. Bone mineral density in periodontally healthy and edentulous postmenopausal women. Ann Periodontol 1998 Jul;3(1):322-6.
- 86. Mohammad A R, Bauer R L, Yeh C K. Spinal bone density and tooth loss in a cohort of postmenopausal women. Int J Prosthodont 1997;10:381–385.

- 87. Earnshaw SA, Keating N, Hosking DJ, Chilvers C E, Ravn P, McClung M, Wasnich RD. Tooth counts do not predict bone mineral density in early postmenopausal Caucasianwomen. EPIC study group. Int J Epidemiol 1998;27:479–483.
- **88.** Celenk C, Celenk P. Evaluation by quantitative magnetic resonance imaging of trabecular bone quality in the dentate and edentulous mandible. Clin Oral Implant Res 19,2008;15–18
- 89. Gasser JA. Assessing bone quantity by pQCT. Bone 1995Oct;17(4 Suppl):145-154.
- 90. Jämsä T, Jalovaara P, Peng Z, Väänänen HK, Tuukkanen J. Comparison of three-point bending test and peripheral quantitative computed tomography analysis in the evaluation of the strength of mouse femur and tibia. J Bone 1998Aug;23(2):155-61.
- **91.** Lochmüller EM, Lill CA, Kuhn V, Schneider E, Eckstein F. Radius bone strength in bending, compression, and falling and its correlation with clinical densitometry at multiple sites. J Bone Miner Res 2002Sep;17(9):1629-38.
- **92.** Molly L. Bone density and primary stability in implants therapy. Clin Oral Implants Res. 2006;17:124–135.
- **93.** Sakakura CE, Grio G, Goncalces D, et al. Radiographic assessment f bone density around integrated titanium implants after ovariectomy in rats. Clin Oral Implants Res 2006;17:134–138.
- **94.** Bassi F, Procchio M, Fava C, Schierano G, Preti G. Bone density in human dentate and edentulous mandibles using computed tomography. Clin Oral Implants Res 1999;10:356-361.

95. Arisan V, Karabuda Z C, Avsever H,

Özdemir T. Conventional multi-slice computed tomography (CT) and cone-beam CT (CBCT) for computerassisted implant placement. Part I: Relationship of radiographic gray density and implant stability. Clin Implant Dent Relat Res 2012.

- **96.** Benavides E,Rios H F, Ganz S D, An CH, Resnik R, Reardon GT, Feldman SJ, Mah J K, Hatcher D, Kim M J. Use of cone beam computed tomography in implant dentistry: the international congress of oral implantologists consensus report. Implant Dent 2012;21:78–86.
- **97.** Fuster-Torres M, Peñarrocha-Diago M, Peñarrocha-Oltra D. Relationships between bone density values from cone beam computed tomography, maximum insertion torque, and resonance frequency analysis at implant placement: a pilot study. Int J Oral Maxillofac Implants 2011;26:1051–1056.
- **98.** Ferrare N, Leite AF, Caracas HC, de Azevedo RB, de Melo NS, de Souza Figueiredo PT. Cone-beam computed tomography and microtomography for alveolar bone measurements. Surg Radiol Anat 2013Aug;35(6):495-502.
- **99.** Nomura Y, Watanabe H, Shirotsu K, Honda E, Sumi Y, Kurabayshi T. Stability of voxel values from conebeam computed tomography for dental use in evaluating bone mineral content. Clin Oral Implants Res 2013;24:543–548.
- 100. González-García R, Monje F. The reliability of cone-beam computed tomography to assess bone density at dental implant recipient sites: a histomorphometric analysis by micro-CT. Clin Oral Implants Res 2012;24:871-879.

**How to cite this article:** Defne Yalçın Yeler, Melike Koraltan, Turgay P Hocaoglu, Canan Arslan, Taner Erselcan, HasanYeler. Bone quality and quantity measurement techniques in dentistry. Cumhuriyet. Dent J 2016;19(1):73-86.